Short Segment Fixation in Spondylolisthesis Using Pedicle Screws AndInterlaminar Fusion with Autologous Bone Graft-Prospective Series of 20 Cases

Satish Kumar¹, Haaris Rasheed^{2#},*Siddhartha Venkata Paluvadi^{3#}, Raj Kumar Meena³,Rahul Khare¹

¹Senior Specialist And Associate Professor, Department Of Orthopaedics, Pgimer& Dr. RML Hospital, New Delhi ²Postgraduate Student, Department Of Orthopaedics, Pgimer& Dr. RML Hospital, New Delhi ³Senior Resident, Department Of Orthopaedics, Pgimer& Dr. RMLHospital, New Delhi *Corresponding author-Siddhartha VenkataPaluvadi#Contributed equally

Abstract

Background: Short segment fixation is an established technique for Spondylolisthesis of the lumbar spine. We combined the technique with interlaminar fusion and followed the patients prospectively. Clinical and radiological outcomes were studied and efficacy of the procedure reviewed. Literature on this procedure is **lacking. Methods:** From November 2013 till September 2014, 20 patients with Spondylolisthesis L4-L5 or L5-S1 were operated with short segment fixation with pedicle screws and interlaminar fusion with autologous bone graft. The follow up duration was for 6 months.

Results: The mean percentage of slip improved from 29.55% preoperatively to 9.90% at 6 months. The mean Denis pain score and Denis work score improved from 3.95 and 3.95 preoperatively to 1.95 and 1.95 respectively at 6 months. At last follow up, superficial infection had occurred in 1 patient. There was no implant failure or neurological deterioration.

Conclusion: Short segment fixation in spondylolisthesis using pedicle screws and interlaminar fusion with autologous bone grafting leads to improved clinical and radiological outcome in patients who have failed to get relieved by conservative therapy. The procedure leads to relief of pain and ability to resume previous work.

I. Introduction

Derived from the Greek "spondylo" meaning vertebra, and "olisthesis" meaning to slip or slide down an incline¹, Spondylolisthesis is a slip of all or part of a vertebra forward on another. Gravity and muscle action apply a caudal force on the lower lumbar vertebrae, which is counteracted by the superior and inferior facets, pedicles, posterior arch and intervertebral disc. Failure of one or more of these structures leads to the forward slippage of the vertebra². Wiltse, Newman and Macnab classified Spondylolisthesis into Dysplastic, Isthmic, Degenerative, Traumatic and Pathological types^{3,4,5}.

The most common presenting symptom is pain, typically a steady ache related to position or posture, suggesting a mechanical component in the cause of pain; aggravated by activity and relieved on rest. More significant symptoms may arise with the development of spinal stenosis. Incidence of disc degeneration in spondylolisthetic patients in the age group of 25-45 is 70%. Torsion and shear forces on the intervertebral disc are increased in spondylolisthesis, leading to accelerated degeneration⁶.

The diagnosis is mainly based on plain radiographs. Lateral view X-ray is most sensitive for viewing anterior slippage of vertebra^{7,8}. MRI offers superior imaging of soft tissue of spine and allows evaluation of pars interarticularis^{9,10}. For patients with no neurological compromise or chronic stable deficit, treatment is conservative. This includes NSAIDS and multimodal approach such as combining drugs with an exercise programme that includes stretching and strengthening components. If symptoms of pain or neurologic deficit significantly disrupt lifestyle and do not improve with conservative treatment, surgical intervention should be considered. Early surgery may prevent more difficult or risky surgeries at a later time.

Surgery can be through a dorsal or a ventral approach. The advantage of ventral approach are complete removal of disc space and large cancellous bony surface available for interbody fusion¹¹. Bone grafting added with internal fixation provides higher fusion rates. But the ventral approach limits visualisation of nerve roots and increases possibility of complications such as impotence, ureteral injury and vascular injury¹². High rates of non union have also been reported for ventral body fusion.

The Dorsal approach has lower morbidity¹³ and fusion is possible through posterior approach or posterolateral approach. Compared with posterolateral fusion, interlaminar fusion has the advantages of less operative time, less damage to the paraspinous muscles and less blood loss¹⁴. Pedicle screw fixation is considered

superior to other forms of internal fixation for lumbar spine. It provides fixation with preservation of lumbar lordosis and provides highly successful arthrodesis even in cases of prior pseudoarthrosis ¹⁵.

Studies on short segment fixation and interlaminar fusion for spondylolisthesis are lacking. Therefore, this study has been done to see the clinicoradiological outcome using short segment fixation with pedicle screws, and interlaminar fusion with autologous bone graft.

II. Patients And Methods

A prospective study was done in 20 patients with Spondylolisthesis, who were admitted in the department of Orthopaedics, PGIMER and Dr. Ram ManoharLohia Hospital, New Delhi from November 2013 till September 2014. Short segment fixation with pedicle screws and interlaminar fusion with autologous bone graft was performed. Patients followed up for 6 months and clinic-radiological outcome was noted. Inclusion criteria was symptomatic cases of Spondylolisthesis aged 20-60 years who were unrelieved by conservative management. We excluded asymptomatic cases, patients with severe osteoporosis, patient with co-morbid conditions contraindicating surgery and patients not consenting to the surgery.

Detailed clinical history and thorough physical examination was done for each patient. Pain status was documented using Denis et al scale. Disability or work status was determined by Denis et al work scale. Radiographs taken included anteroposterior and lateral view of the lumbar spine, standing lateral view, flexion and extension views and an oblique view. Radiographs were analysed. MRI of the involved spinal segment was done to know the status of cord, disc and nerve root. Investigations required for pre-anaestheticcheck up were carried out. Prophylactic antibiotics were started in all the cases six hours before surgery.

All surgical procedures were performed under general anesthesia with endotracheal intubation, with the patients placed in prone position on the operating table. A posterior midline approach was used. The position of the four pedicles of the involved vertebra i.e either L4 and L5 or L5 and S1 were identified and confirmed by image intensifier. A probe was then used to enter the pedicle under C-arm control. Once the pedicle screw track was created, it was sounded, markers were placed and radiographs were obtained in both the AP and lateral planes to confirm proper positioning. The length of pedicle screw was confirmed by use of the depth gauge. Pedicle screws of appropriate diameter (usually 4.5 mm) were inserted into the involved vertebrae. After insertion of screws, hemilaminectomy was performed on the side of maximum compression to decompress the cord. In cases of bilateral compression, both sides were decompressed. Rods with appropriate length were contoured and inserted into the end screw extender sleeves. Reduction achieved in process of distraction was accepted and no further attempts at reduction were done (Figure 1). Interlaminar fusion was done with autologous bone graft and incision was closed in layers over drain.

Log rolling every 2 hours was started immediate post operatively. Drain was removed at day 2 and suture removal was done on post-operative day 12. Mobilization was allowed with lumbosacral brace as tolerated. Scoring of outcome was done at 6 week, 3 months and 6 months. Back pain and work status was assessed by Denis *et al* pain scale and work scale, and radiological improvement was assessed by Meyerding grading system immediately after the surgery, at 6 weeks, 3 months, and 6 months. Serial radiographs of patient no.7 are shown in Figure 2.

Meyerding Grading System calculates slip grade by determining the ratio between the anteroposterior diameter of the top of the cephalad vertebra and the distance the caudad vertebra has slipped anteriorly.

- **Grade 1:** displacement of 25% or less.
- **Grade 2:** displacement between 25% and 50%
- **Grade 3:** displacement between 50% and 75%
- **Grade 4:** displacement of more than 75%

Statistical analysis was done using appropriate methods using SPSS version 21.0.

III. Results

There were 7 women and 13 men with an average age of 44.35 years. 14 patients had Spondylolisthesis of L5-S1 and 6 patients had Spondylolisthesis at L4-L5. 7 patients (35%) had a grade 1 slip, 10 patients (50%) had a grade 2 slip, while 3 patients (15%) had a grade 3 slip.

The average forward translation of the involved vertebral body on the caudal vertebral body was significantly reduced from preoperative measure on the first postoperative (p<0.005) and the final follow-up radiograph (p<0.005). The translation was 29.55 + 16.58% preoperatively, 9.95 + 17.13% at immediate post operative period, 9.65 + 17.02% on postoperative follow up at 6 weeks, 9.95 + 17.14% at 3 months follow up and 9.90 + 17.12% at 6 months follow up (Table 1). The postoperative and follow-up measures of forward translation were not significantly different. Thus the reduction gained during surgery was not lost on a follow up of 6 months.

The Denis et al pain scale ¹⁶ grades pain from 1 i.e. no pain to 5 i.e. constant severe pain needing chronic medication. The mean Denis et al pain scale (Min 1 to Max 5) reduced from 3.95 preoperatively to 2.25 at 6 weeks and 1.95 at 6 months (Table 2).

The Denis et al work score ¹⁶ grades the ability to work from 1 i.e. return to previous employment or physically demanding activities to 5 i.e. no work and patient being completely disabled.

The mean Denis et al work score (Min 1 to Max 5) of 3.95 in preoperative period improved to 2.6 at 6 weeks, 2.0 at 3 months and 1.95 at 6 months follow up (Table 3). Improvement in both pain and work scale were found to be statistically significant (p<0.0005).

Though Meyerding grading, Denis Pain and Work Scale all show significant improvement at 6 months, correlation between clinical outcome (pain and work scales), and reduction in grade of slip was not found to be significant (p>0.05). Reduction in pain score was found to be significantly correlated (p<0.05) with improvement in work score, meaning that decrease in pain led to improvement in work status of the patient. It was observed that reduction in grade of slip was not related to improvement in pain or work score of the patient.

Out of 20 patients in our study, 1 patient developed superficial wound infection which was managed successfully with antibiotic coverage after performing culture and sensitivity of wound discharge. There was no implant failure or neurological deterioration post operatively.

IV. Discussion

Spondylolisthesis literally means slipping of one vertebra over the other. This most commonly occurs due to defect in pars interarticularis, but can also take place due to defect in bony hook that includes the pedicle, inferior facets of cranial vertebra, and superior facets of caudal vertebra. This causes increased stress on the mechanical stability of spine which allows forward slippage at the involved vertebral level. The treatment modalities for spondylolisthesis essentially include a mandatory conservative therapy trial, which includes restricted activity, spinal flexion exercises, NSAIDs, bracing and physiotherapy. Sunakiet al¹⁷ found that patients treated with flexion exercise regime were less likely to require job modification or limit their activities because of pain. They advised surgical intervention in patients in who exercise regime failed to provide relief. Our study included patients only after they failed to get relief from trial of conservative therapy and were willing for surgical intervention.

Moller et al¹⁸ in their prospective randomised study in 111 patients of adult isthmic spondylolisthesis concluded that, surgical management improves function and relieves pain more efficiently than an exercise regime. A number of published studies have shown that surgical management is supported in patients of spondylolisthesis and who did not get relief from conservative treatment ^{18,19,20}.

The mean age of patients in our study was 44.35 years. Males were found to be more affected than females with a ratio of 1.86:1. In a prospective cohort study conducted by Denard PJ et al²¹ involving 300 patients, it was found that prevalence of spondylolisthesis increased with age and overall was higher among older men than women. Our study is consistent with these results. Also, spondylolisthesis is found to be more in weight lifters, gymnast and sportspersons.

In our study, 40% patients had defect at L4-L5 level, while 60% patients had lesion at L5-S1 level. In a study conducted by Roche et al²², there was greater involvement at L5-S1 level (82.1%) than L4-L5 level (11.3%). Higher levels were rarely involved. Our findings correlate to this study.

Naderiet al²³ had found that in cases of lumbosacral spondylolisthesis, short segment posterior stabilisation does not require surgical reduction and can attain measurable reduction by distacton. In our study, the average slip in pre-operatively was 29.55%. This improved to average 9.95% (p<0.005) in immediate post op period, 9.65 in follow up at 6 weeks, 9.95 in follow up at 3 months and 9.90 in follow up at 6 months. This was found to be statistically significant at p<0.005. Liu ZD et al²⁴ found that using polyaxial screw and rod fixation system was simple and showed satisfactory radiographic characteristics and favourable clinical result. Our study also has similar findings.

Jiang WY et al²⁵ in their study concluded that surgical reduction in lumbar spondylolisthesis can improve spinopelvic balance and lead to satisfactory outcome. They found that clinical outcomes were better than proportion of slip reduction; less reduction demonstrated worse clinical outcomes. In our study, preoperative average pain score was found to be 3.95, which improved to 2.25(p<0.0005) at 6 weeks follow up, and final average score was 1.95 (p<0.0005) at 6 months post op. This decrease in pain score when compared in preoperative period to subsequent follow ups was found to be statistically significant. There was no statistical significance between reduction of slip percentage and reduced pain score (p>0.05). In the study conducted by Hagenmaieret al²⁶ it was concluded that clinical outcome was not related to obtained radiographic reduction of the slipped vertebra in patients with a lumbar fusion for low grade spondylolisthesis. In our study also reflected this finding.

Average work score, as calculated using Denis et al work scale in our study was found to be 3.35 pre operatively. This improved to 2.6 at 6 week follow up (p<0.05), score of 2 at 3 month follow up (p<0.005) and

finally 1.95 at end of 6 months (p<0.0005). This is statistically significant. The study conducted by Lian XF et al^{27} found that clinical outcomes are independent of slip grade. Overall, the improvement in work status after surgery, when compared between preoperative period and regular follow ups was found to be significant (p<0.0005).

Pain score and work score improved over each follow up. It was found that reduction in pain score was significantly related with improvement in pain (p<0.05). Oberlinner C et al²⁸ had shown back pain and stress perception are correlated with each other and both are negatively associated with work ablity. Moreover, Mesas AE et al²⁹ in a study on the Spanish population showed that workers with chronic back pain were more likely to be absent from work for longer. Our study correlates with these studies.

The results of our series clearly demonstrate the ability of this technique to correct slippage in spondylolisthesis, evident by the statistically significant (P<0.005) reduction of percentage of slip. Out of those operated, all patients had improvement in clinical outcome which was significant as compared to their status before operative intervention (p<0.005). The overall improvement in pain and work scale was better at subsequent follow up. Statistical analysis shows that as the pain improved, the work score of the patient also improved and this correlation was found to be statistically significant (p<0.05). Clinical outcomes did not significantly correlate with correction in grade of slip (as determined by Meyerding grading), though this might be due to the small study numbers. This suggests that the amount of reduction or correction in lordosis does not have much effect on the relief of symptoms.

V. Conclusion

The findings of this study showed that short segment fixation in spondylolisthesis using pedicle screws and interlaminar fusion with autologous bone grafting leads to improved clinical and radiological outcome in patients who have failed to get relieved by conservative therapy. The procedure leads to relief of pain and ability to resume previous work. However, reduction in grade of slippage was not found to be related to improvement in pain and work status of the patient. Longer follow up is needed for radiological assessment of interlaminar fusion.

Limitations of this study include the relatively small number of patients and lack of a control group of patients.

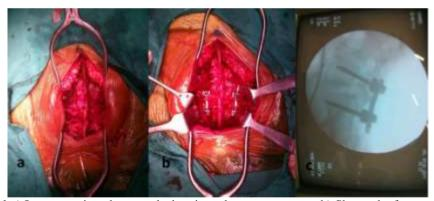

(Fig 1.a) Intraoperative photograph showing adequate exposure. b) Shows the four requisite pedicle screws inserted and rods distracted. c) Shows C-arm picture after instrumentation.

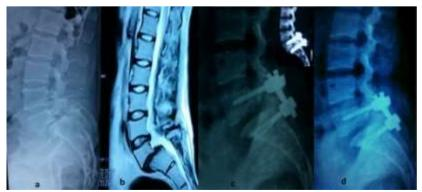

Fig 2.Patient no.7. a) Preoperative lateral view showing Grade 2 Spondylolisthesis at L5-S1 level. b) Preoperative MRI in sagittal section. c) X Ray at 6 weeks follow up; Inset shows immediate post op CT. d) X ray lateral view at 6 months follow up.

Table 1: Percentage of slip Preoperatively and Postoperatively. There is a statistically significant reduction in slip which at 6 months post op

slip which at 6 does not recur.

PAIN SCORE	Mean ± StdDev	Median	Min-Max	P value
Preop	3.95 ± 0.6	4	3-5	-
PostOp Day1	3.95 ± 0.6	4	3-5	1
6 Weeks	2.25 ± 0.55	2	1-3	<.0005
3 Months	2 ± 0.56	2	1-3	<.0005
6 Months	1.95 ± 0.51	2	1-3	<.0005

Percentage of Slip	Mean ± StdDev	Median	Min-Max	P value
Pre Operative	29.55 ± 16.58	30	7-65	-
Post Operative Day 1	9.95 ± 7.13	10	0-27	<.0005
6 Weeks	9.65 ± 7.02	10	0-26	<.0005
3 Months	9.95 ± 7.14	11	1-26	<.0005
6 Months	9.9 ± 7.12	11	1-26	<.0005

Table 2: Denis et al pain score preoperatively, at postop day 1, 6 weeks, 3 months and 6 months post op. There is statistically significant reduction in pain 6 weeks onwards.

Table	3.Den	is et al	work	score
rame	-7-17511	us et ai	WUIK	SCOLE

	Mean ±		Min-	
Work Score	StdDev	Median	Max	P value
Pre Operative	3.35 ± 0.67	3	2-5	-
Post Operative Day 1	3.35 ± 0.67	3	2-5	1
6 Weeks	2.6 ± 0.94	2.5	1-4	<.0005
3 Months	2 ± 0.79	2	1-4	<.0005
6 Months	1.95 ± 0.83	2	1-4	<.0005

Acknowledgements/Conflicts Of Interest

No benefits in any form have been received or will be received from a commercial party related directly or indirectly to the subject of this article.

References

- [1]. Nachemson A, WiltseLL: Spondylolisthesis, editorial. Clinorthop 117:2-3,1976
- [2]. Charles Edwards II & Mark Weidenbaum. Spodylolisthesis: Introduction. In: Keith H. Bridwell& Ronald L. DeWalded. The Textbook of Spinal Surgery, 3rd edition Volume I. Philadelphia: Lippincott Williams & Wilkins; 2011;chapter 57:553-555
- [3]. MacNab, I.: Paper read at the meeting of the Inter- national Society for the Study of the Lumbar Spine, London, 1975
- [4]. Newman, P.H.: Etiology of spondylolisthesis. J. Bone and Joint Surg., 45-B:39, 1963.
- [5]. Newman, P.H.: Paper read at the meeting of the International Society for the Study of the Lumbar Spine, London, 1975.
- [6]. Farhan HF (1980): the pathological anatomy of degenerative spondylolisthesis: a cadaver study. Spine 5:412-418.
- [7]. Day, M.O. (1991) "Spondylolyticspondylolisthesis in an athelete". Chiropractic Sports Medicine, 5(4), 91-7.
- [8]. Schafer R.C., Chiropractic Management of Sports & Recreational Injuries. William and Wilkins. 1986: 443-44.
- [9]. Jinkins JR, Matthes JC, Sener RN, et al: Spondylolysis, spondylolisthesis, and associated nerve root entrapment in the lumbosacral spine: MR evaluation. AJR Am J Roentgenol 159:799-803, 1992.
- [10]. Johnson DW, Farnum GN, Latchaw RE, et al: MR imaging of pars interarticularis. AJR Am J Roentgenol 152:327-332, 1989.
- [11]. Shirado O, Zdeblick TA, McAfeePC, et al: Biomechanical evaluation of methods of posterior stabilisation of the spine and posterior lumbar interbody arthrodesis for lumbosacral isthmic spondylolisthesis. Acalf-spine model. J Bone Joint Surg 73A:518-526, 1991.
- [12]. Newman PH: Surgical treatment of spondylolisthesis in the adult. Clinorthop 117:106-111, 1976
- [13]. Si M, Yang ZP, Li ZF, Yang Q, Li JM. Anterior versus posterior fixation for the treatment of lumbar pyogenic vertebral osteomyelitis. Orthopedics. 2013 Jun;36(6):831-6. doi: 10.3928/01477447-20130523-33. PubMed PMID: 23746024.
- [14]. Cheng-MengGe, Yu-Ren Wang, Sheng-Dan Jiang, Lei-Sheng Jiang. Thorcolumbar burst fractures with neurological deficit treated with posterior decompression and interlaminar fusion. Eur Spine J. 2011; 20(12): 2195-2201
- [15]. Dickman CA, Fessler RG, MacMillan M, Haid R W. Transpedicular screw-rod fixation of the lumbar spine: operative technique and outcome in 104 cases, J neurosurg. 1992 Dec;77(6):860-70.
- [16]. Denis F. The three column spine and its significance in the classification of acute thoracolumbar spinal injuries. Spine (Phila Pa 1976).1983;8:817–31.
- [17]. Sinaki M, Lutness MP, Ilstrup DM, Chu CP, GramseRR.Lumbarspondylolisthesis: retrospective comparison and three-year follow-up of two conservative treatment programs. Arch Phys Med Rehabil. 1989 Aug;70(8):594-8. PubMed PMID: 2527488.
- [18]. Moller H, Hedlund R. Surgery versus conservative management in adult isthmic spondylolisthesis-a prospective randomised study: part 1.Spine (Phila Pa 1976) 2000;25:1711-1715.
- [19]. Weinstein JN, Lurie JD, Tosteson TD, et al. Surgical versus non-surgical treatment for lumbar degenerative spondylolisthesis, N Engl J Med 2007;2257-2270

- [20]. Bouras T, Korovessis P. Management of spondylolysis and low-grade spondylolisthesis in fine athletes. A comprehensive review. Eur J OrthopSurgTraumatol. 2014 Nov 14. [Epub ahead of print] PubMed PMID: 25394940.
- [21]. Denard PJ, Holton KF, Miller J, Fink HA, Kado DM, Yoo JU, Marshall LM; Osteoporotic Fractures in Men (MrOS) Study Group.Lumbarspondylolisthesis among elderly men: prevalence, correlates, and progression. Spine (Phila Pa 1976). 2010 May 1;35(10):1072-8.
- [22]. Roche MB, Rowe GG. The incidence of separate neural arch and coincident bone variations; a survey of 4,200 skeletons. Anat Rec. 1951 Feb;109(2):233-52. PubMed PMID: 14811059.
- [23]. Naderi S, Manisali M, Acar F, Ozaksoy D, Mertol T, Arda MN. Factors affecting reduction in low-grade lumbosacral spondylolisthesis. J Neurosurg. 2003 Sep;99(2 Suppl):151-6
- [24]. Liu ZD, Li XF, Qian L, Wu LM, Lao LF, Wang HT. Lever reduction using polyaxial screw and rod fixation system for the treatment of degenerative lumbar spondylolisthesis with spinal stenosis: technique and clinical outcome. J OrthopSurg Res. 2015 Feb 15:10(1):29. doi: 10.1186/s13018-015-0168-x.
- [25]. Jiang WY, Xu RM, Ma WH, Zhao LJ, Zhou LJ, Yu L, Li J.[Effect of reduction on spino-pelvic parameters in treating high-grade lumbar spondylolisthesis]. ZhongguoGu Shang. 2014 Sep;27(9):726-9.
- [26]. Hagenmaier HS, Delawi D, Verschoor N, Oner F, van Susante JL. O correlation between slip reduction in low-grade spndylolisthesis or change in neuroforaminal morphology and clinical outcome. BMC Musculoskelet Discord. 2013 Aug 19;14:245.
- [27]. Lian XF, Hou TS, Xu JG, Zeng BF, Zhao J, Liu XK, Zhao C, Li H. Posterior lumbar interbody fusion for aged patients with degenerative spondylolisthesis: is intentional surgical reduction essential? Spine J. 2013 Oct;13(10):1183-9. doi: 10.1016/j.spinee.2013.07.481.
- [28]. Oberlinner C, Yong M, Nasterlack M, Pluto RP, Lang S.Combined effect of back pain and stress on work ability. Occup Med (Lond). 2015 Mar; 65(2):147-53.
- [29]. Mesas AE, González AD, Mesas CE, de Andrade SM, Magro IS, del Llano J. The association of chronic neck pain, low back pain, and migraine with absenteeism due to health problems in Spanish workers. Spine (Phila Pa 1976). 2014 Jul 1;39(15):1243-53.

DOI: 10.9790/0853-1506089499 www.iosrjournals.org 99 | Page